

## EFFECT OF COMBINED THERAPY WITH IMIDOCARB AND PREDNISOLONE ON HEMATOLOGICAL PARAMETERS IN DOGS INFECTED WITH *BABESIA CANIS*

Nevidnyk-Pravda A. Yu., Ushakova H. O.

Oles Honchar Dnipro National University, Dnipro, Ukraine, e-mail: aaasssaaa079@gmail.com

**Summary.** *Babesia canis* infection is a significant tick-borne hemoprotozoan disease in dogs, often causing hemolytic anemia and alterations in hematological parameters. This study aimed to evaluate the effect of combined therapy with imidocarb and prednisolone on hematological indices in naturally infected dogs. Thirteen dogs showing initial clinical signs of *B. canis* infection were included in the study. Infection was confirmed via microscopic examination of blood smears. Hematological parameters, including erythrocyte count, hemoglobin concentration, hematocrit, mean corpuscular volume (MCV), mean corpuscular hemoglobin concentration (MCHC), red cell distribution width (RDW), leukocyte and platelet counts, and total protein, were measured before and after therapy. Treatment consisted of a single simultaneous administration of imidocarb (7 mg/kg) and prednisolone (2.2 mg/kg) within the first 24 hours after diagnosis. Following therapy, significant improvements were observed in red blood cell count, hemoglobin concentration, hematocrit, platelet count, and leukocyte distribution, indicating partial restoration of erythrocyte mass and enhancement of inflammatory and regenerative responses. MCHC, RDW, and total protein showed minimal changes, but overall trends suggest effective alleviation of hemolytic anemia and stabilization of hematological status. The findings support the use of combined imidocarb and prednisolone therapy as an effective early intervention for dogs naturally infected with *B. canis*.

**Keywords:** hemolytic anemia, tick-borne infections, blood

**Introduction.** Babesiosis is one of the most common transmissible protozoan diseases of dogs, caused by members of the genus *Babesia*, of which *Babesia canis* is the most clinically significant (Birkenheuer et al., 2020; Bajer et al., 2022). The disease is characterized by damage to erythrocytes, leading to the development of hemolytic anemia, thrombocytopenia, leukocyte changes, and a systemic inflammatory response (Boozer and MacIntire, 2003; Eichenberger et al., 2016). Clinical manifestations vary from mild apathy and fever to severe complications such as shock, multiple organ failure, and death (Solano-Gallego et al., 2016; Strobl et al., 2020).

*B. canis* is transmitted by the bite of infected ticks, mainly *Dermacentor reticulatus*, whose activity is regulated by seasonal and climatic factors (Kohn et al., 2019; Rubel et al., 2020). Given the expansion of the vector range and changing climatic conditions, the spread of babesiosis among dogs in Europe and other regions shows a tendency to increase, making this disease a pressing problem in veterinary medicine (Bajer et al., 2022; Weingart et al., 2023). This expansion is evidenced by reports of canine babesiosis in previously non-endemic areas, underscoring its emerging status (Pawelczyk et al., 2022). Regional studies in Eastern Europe, such as in Kharkiv Region of Ukraine, have demonstrated high levels of *Ixodes ricinus* tick infestation with *Babesia* spp., with infection rates reaching up to 35.8% in adult ticks and a resulting 36.9% infection rate among dogs following tick bites, highlighting the significant local risk (Sumakova et al., 2025).

Modern treatment of babesiosis is based on the use of antiprotozoal drugs, in particular imidocarb dipropionate, which has demonstrated high efficacy in eradicating the parasite (Penzhorn et al., 1995; Baneth, 2018). While

other drugs like doxycycline have been explored for prophylactic purposes, their efficacy in treatment is limited, highlighting the need for effective therapeutic protocols (Vercammen, De Deken and Maes, 1996). However, imidocarb does not always prevent severe hematological disorders and can cause side effects, including hepatotoxicity and nephrotoxicity (Kock and Kelly, 1991; Máthé, Dobos-Kovács and Vörös, 2007). Furthermore, the emergence of drug resistance is a growing concern in the control of protozoan parasites, which could potentially compromise the efficacy of existing treatments (De Koning, 2017). In this regard, researchers suggest a combination therapy that includes glucocorticoids, in particular prednisolone, to reduce the inflammatory response and immunopathological damage to the blood (Schoeman and Herrtage, 2008; Sikorski et al., 2010). Previous experimental and clinical studies have shown that the combination of antiprotozoal treatment and corticosteroids can accelerate the recovery of hematological parameters, such as red blood cell, hemoglobin, and platelet levels, and reduce the risk of complications (Reyers et al., 1998; Brandão, Hagiwara and Myiashiro, 2003; Máthé et al., 2006). The immune response to *B. canis* is complex, and understanding the duration of protective immunity following infection or treatment remains a critical area of investigation (Vercammen, De Deken and Maes, 1997). However, most of the existing data are limited to individual clinical cases or experimental models, and there are not enough systematic studies on the effect of combination therapy on the hematopoietic system of dogs with natural infection with *B. canis*.

Therefore, evaluating the effect of combination therapy with imidocarb and prednisolone on

hematological parameters in dogs infected with *B. canis* is of utmost importance to optimize the treatment strategy, reduce the risk of complications, and increase the survival of the animals.

*B. canis* infection is a significant tick-borne hemoprotozoan disease in dogs, frequently causing hemolytic anemia and alterations in hematological parameters. Previous investigations have documented pronounced reductions in red blood cell count, hemoglobin concentration, and hematocrit in infected canines, reflecting severe anemia due to parasite-driven hemolysis (Boozer and MacIntire, 2003; Bajer et al., 2022). The prevalence and clinical significance of this disease are recognized not only in Europe but also in other parts of the world, as highlighted in regional reviews (Panti-May and Rodríguez-Vivas, 2020). Studies from endemic regions, such as Ukraine, report a high incidence of the disease following tick exposure, with over 46% of dogs developing babesiosis after being bitten by an infected tick, underscoring the substantial burden of the disease in these areas (Sumakova et al., 2025). Studies evaluating therapeutic approaches, particularly the administration of imidocarb, have reported partial restoration of erythrocyte mass and initiation of erythropoietic regeneration (Máthé et al., 2006; Máthé, Dobos-Kovács and Vörös, 2007; Baneth, 2018).

Mild declines in total protein levels have been associated with subtle disturbances in protein metabolism, possibly linked to inflammatory processes and tissue healing (Birkenheuer et al., 2020). Hematological indices such as mean corpuscular volume (MCV), mean corpuscular hemoglobin concentration (MCHC), and red cell distribution width (RDW) in previous studies have demonstrated a microcytic pattern with minimal changes in hemoglobin per erythrocyte, suggesting early regenerative activity and limited variability in red cell size (Onishi et al., 1993; Brandão, Hagiwara and Myiashiro, 2003).

Red blood cell alterations reported in the literature indicate that *Babesia* infection triggers both direct hemolytic effects and compensatory erythropoietic responses. Pre-treatment microcytosis and slightly reduced MCHC may reflect iron redistribution and hindered hemoglobin production due to infection-associated inflammation (Máthé et al., 2006; Birkenheuer, 2021). Gradual restoration of MCV and MCHC following effective therapy has been documented, indicating recovery of erythropoiesis after parasite clearance.

Thrombocytopenia is consistently observed in *Babesia*-infected dogs, reflecting platelet depletion through immune-mediated destruction, splenic sequestration, and direct parasitic effects on megakaryocytes (Scheepers et al., 2011; Strobl et al., 2020). Studies have shown partial restoration of platelet counts following antiparasitic therapy, highlighting the benefit of early intervention.

Leukocyte dynamics in canine babesiosis have also been described, with initial leukopenia and post-

treatment neutrophilia accompanied by persistent lymphopenia, reflecting ongoing inflammation and modulation of the immune response (Wykes et al., 2014; Eichenberger et al., 2016; Solano-Gallego et al., 2016). Serial monitoring of these parameters has been emphasized as valuable for prognostic evaluation and guiding supportive care (Solano-Gallego et al., 2016; Weingart et al., 2023).

Finally, regional differences in *Babesia* species and vector ecology have been reported to influence the severity and pattern of hematological alterations, underlining the importance of local epidemiological knowledge in clinical management (Rubel et al., 2020; Bajer et al., 2022). Collectively, these studies underscore the complexity of hematological responses in canine babesiosis and the critical role of prompt and targeted therapeutic interventions (Penzhorn et al., 1995; Baneth, 2018; Weingart et al., 2023).

This study **aimed** to evaluate the effect of combined therapy with imidocarb and prednisolone on hematological indices in naturally infected dogs. To achieve this aim, 13 dogs naturally infected with *B. canis* were included in the study. The following tasks were set: to confirm infection by microscopic examination of blood smears; to study the dynamics of hematological parameters, including erythrocyte count, hemoglobin concentration, hematocrit, mean corpuscular volume (MCV), mean corpuscular hemoglobin concentration (MCHC), red cell distribution width (RDW), leukocyte and platelet counts, and total protein; to evaluate the effect of combined therapy with imidocarb (7 mg/kg) and prednisolone (2.2 mg/kg) on these hematological parameters.

**Materials and methods.** A clinical study on the effect of combined therapy with imidocarb and prednisolone on hematological parameters in dogs infected with *B. canis* was conducted. The study included 13 dogs that exhibited the first signs of *B. canis* infection at the time of the initial veterinary consultation, which was confirmed by the results of blood smear analysis. This diagnostic method, involving the microscopic identification of intraerythrocytic parasites on stained blood smears, is a well-established and reliable technique for confirming acute *Babesia* infection, as utilized in other regional studies (Sumakova et al., 2025). The study was carried out from February to April 2024 at the Veterinary Complex 'Peredovyi' in Dnipro (Amur-Nizhnyodniprovsky District). The animals represented various age groups, breeds, and sexes. Dogs with diagnosed concomitant diseases or with incomplete or unreliable laboratory data were excluded from the study. Detection of *B. canis* parasites in erythrocytes was performed using thin blood smears stained with fast-acting LEUCODIF 200 dye (Erba Lachema, Czech Republic), followed by examination under 100× magnification using an optical microscope Leica DM4 (Germany) (Fig. 1). Intraerythrocytic forms of the parasite were identified and documented.



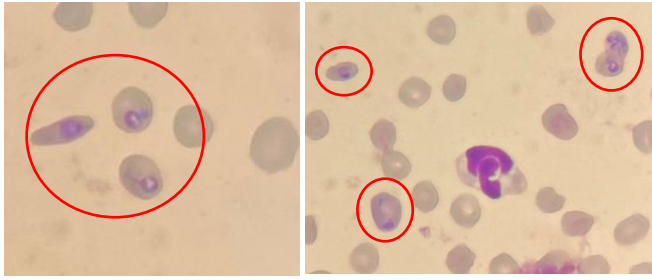

**Figure 1.** Blood smear from dogs infected with *B. canis* (Leucodiff stain,  $\times 100$  oil immersion, NA 1.25). Intraerythrocytic forms of the parasite are clearly visible and indicated with a red circle.

For hematological analysis, blood samples were collected from the cephalic or saphenous vein into EDTA-containing tubes. The following parameters were measured: erythrocyte count, hemoglobin concentration, leukocyte count, platelet count, mean corpuscular hemoglobin concentration (MCHC), erythrocyte distribution width (RDW), total protein, and hematocrit. These parameters were analyzed using an automatic hematological analyzer MicroCC-20 Plus (HTI, USA). Quantitative assessment of segmented neutrophils and lymphocytes was performed by microscopic counting on stained blood smears.

The main period of treatment was the first 24 hours, during which dogs received combined therapy with imidopyran (Arterium, Ukraine, 7 mg/kg) and prednisolone (Darnitsa, Ukraine, 2.2 mg/kg) administered simultaneously. Clinical signs and hematological parameters were monitored at baseline, during treatment, and after completion of therapy.

Animal handling and all procedures were performed following the recommendations of the 'European Convention for the Protection of Vertebrate Animals Used for Experimental and Other Scientific Purposes' (CE, 1986) and Council Directive 2010/63/EU (CEC, 2010), and under Art. 26 of the Law of Ukraine No. 3447-IV of 21.02.2006 'About protection of animals from cruel treatment' (VRU, 2006) and basic bioethical

principles (Simmonds, 2017). Under the current procedure, the research program was reviewed and approved by the Bioethics Committee of the Veterinary Complex 'Peredovyi' (Dnipro, Ukraine).

A range of statistical methods was applied to evaluate hematological changes associated with the combined therapy. Descriptive statistics were calculated to determine mean, median, mode, standard deviation, and variance for both the control group and the treated group. Differences in mean values were analyzed using the Student's *t*-test, and analysis of variance (ANOVA) was applied to compare mean values across different time points and groups (Van Emden, 2019).

**Results and discussion.** Key hematological parameters were analyzed in dogs at three stages: clinically healthy (control group), before treatment, and after treatment of babesiosis.

In infected dogs, the RBC (Fig. 2a) count was significantly reduced before treatment to  $3.59 \pm 0.37 \times 10^6/\mu\text{L}$  ( $P < 0.0001$ ;  $F = 0.0107$ ), indicating pronounced anemia due to parasite-induced hemolysis. Following therapy, the RBC partially recovered to  $4.20 \pm 0.27 \times 10^6/\mu\text{L}$  ( $P = 0.0001$  compared to pre-treatment;  $F = 0.2763$ ), reflecting improvement in hematological status.

Hemoglobin levels (Fig. 2b) also decreased markedly before treatment to  $83.42 \pm 2.96$  g/L ( $P < 0.0001$ ;  $F = 0.0250$ ) and rose to  $90.77 \pm 3.38$  g/L after therapy ( $P < 0.0001$ ;  $F = 0.6554$ ), indicating partial restoration of oxygen-carrying capacity.

Hematocrit (Fig. 2c) followed a similar trend, dropping to  $22.54 \pm 1.45\%$  before treatment ( $P < 0.0001$ ;  $F = 0.0955$ ) and increasing to  $26.92 \pm 1.42\%$  after therapy ( $P < 0.0001$ ;  $F = 0.9457$ ), demonstrating improvement in erythrocyte volume fraction.

In infected dogs, the mean total protein level (Fig. 3) was slightly reduced before treatment at  $65.59 \pm 2.26$  g/L ( $P = 0.1300$ ;  $F = 0.1845$ ) and decreased further to  $63.06 \pm 1.55$  g/L after therapy ( $P = 0.0038$ ;  $F = 0.2081$ ), suggesting mild alterations in protein metabolism during infection.



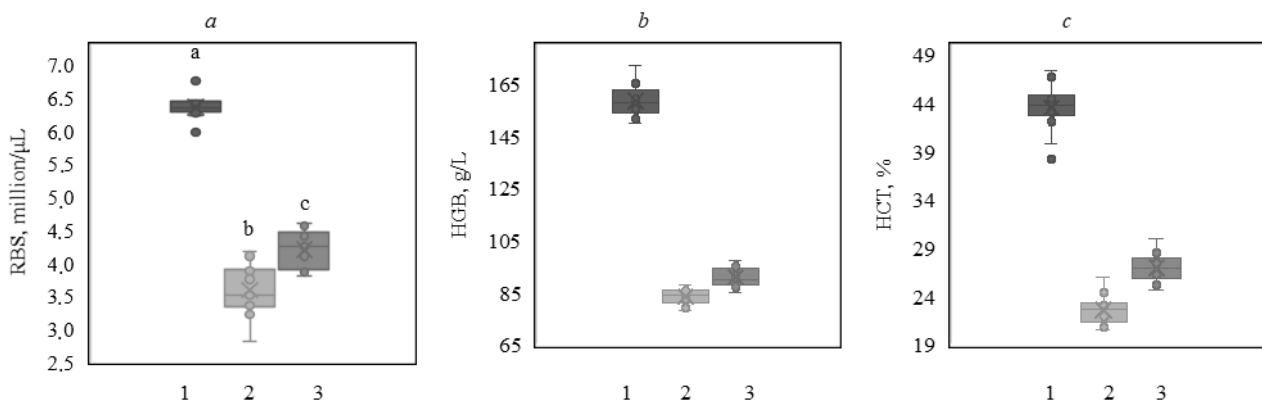

**Figure 2.** Comparative analysis of erythrocyte indices in dogs: (a) red blood cell count, (b) hemoglobin concentration, and (c) hematocrit values ( $\bar{x} \pm \text{SD}$ ,  $n = 13$ ): 1 — clinically healthy control dogs, 2 — infected dogs before therapy, 3 — infected dogs after therapy; <sup>a,b,c</sup> — mean values with unlike letters were significantly different between the groups ( $P < 0.05$ ).

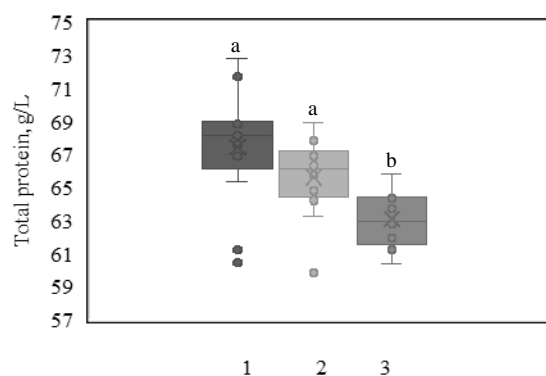

**Figure 3.** Serum total protein concentrations in control dogs and in animals with babesiosis prior to and following treatment ( $x \pm SD$ ,  $n = 13$ ): 1 — clinically healthy control dogs, 2 — infected dogs before therapy, 3 — infected dogs after therapy; <sup>a,b,c</sup> — mean values with unlike letters were significantly different between the groups ( $P < 0.05$ ).

In infected dogs, MCV (Fig. 4a) decreased to  $63.45 \pm 2.49$  fL before treatment ( $P = 0.0178$ ;  $F = 0.4335$ ) and slightly increased to  $64.69 \pm 2.59$  fL after therapy ( $P = 0.2423$ ;  $F = 0.8904$ ), indicating microcytic erythrocytes and an early regenerative response.

MCHC (Fig. 4b) remained relatively stable, measuring  $36.21 \pm 5.58$  g/dL before treatment and  $35.72 \pm 6.81$  g/dL after therapy ( $P > 0.05$ ), suggesting limited changes in hemoglobin concentration per erythrocyte. RDW (Fig. 4c) showed minimal variation, with values of  $15.99 \pm 1.04\%$  before treatment and  $15.67 \pm 1.05\%$  after therapy ( $P > 0.05$ ), indicating little change in erythrocyte size distribution.

In infected dogs, platelet count (Fig. 5) dropped sharply to  $38.23 \pm 6.20 \times 10^3/\mu\text{L}$  before treatment ( $P < 0.0001$ ;  $F = 0.0000$ ) and partially recovered to  $65.15 \pm 4.80 \times 10^3/\mu\text{L}$  after therapy ( $P < 0.0001$ ;  $F = 0.3370$ ), highlighting severe thrombocytopenia during acute infection and improvement following treatment.



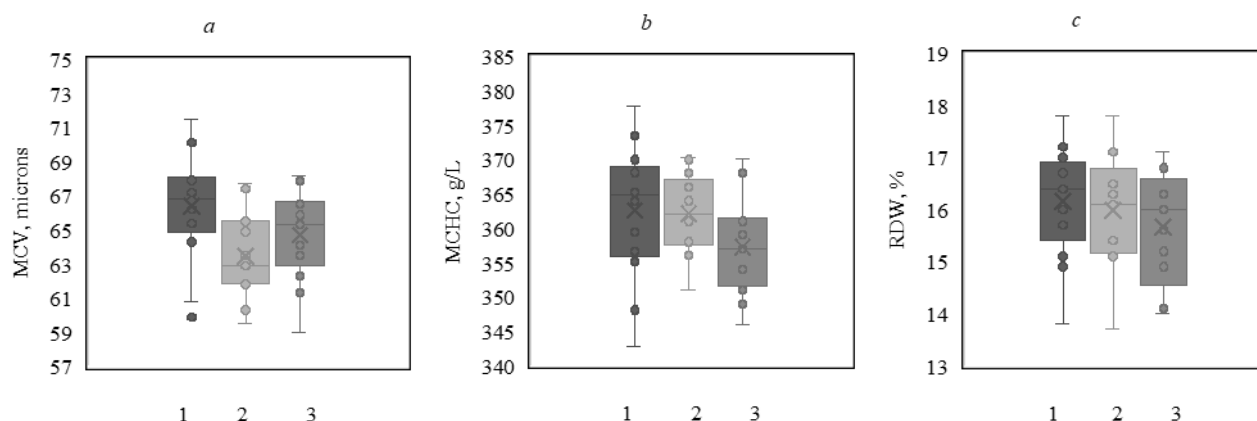

**Figure 4.** Erythrocyte indices in dogs naturally infected with *B. canis*: (a) mean corpuscular volume (MCV), (b) mean corpuscular hemoglobin concentration (MCHC), and (c) red cell distribution width (RDW) ( $x \pm SD$ ,  $n = 13$ ): 1 — clinically healthy control dogs, 2 — infected dogs before therapy, 3 — infected dogs after therapy; <sup>a,b,c</sup> — mean values with unlike letters were significantly different between the groups ( $P < 0.05$ ).



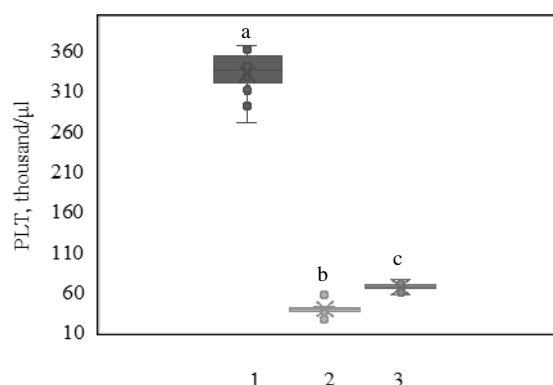

**Figure 5.** Platelet counts (PLT) in control dogs and in dogs infected with *B. canis* before and after treatment ( $x \pm SD$ ,  $n = 13$ ): 1 — clinically healthy control dogs, 2 — infected dogs before therapy, 3 — infected dogs after therapy; <sup>a,b,c</sup> — mean values with unlike letters were significantly different between the groups ( $P < 0.05$ ).

In infected dogs, WBC count (Fig. 6a) decreased to  $7.08 \pm 0.60 \times 10^3/\mu\text{L}$  before treatment ( $P < 0.0001$ ;  $F = 0.0676$ ) and increased to  $11.68 \pm 0.79 \times 10^3/\mu\text{L}$  after therapy ( $P < 0.0001$ ;  $F = 0.6319$ ).

Segmented neutrophils (Fig. 6b) rose from  $60.66 \pm 1.88\%$  before treatment to  $73.66 \pm 1.63\%$  after therapy ( $P < 0.0001$ ;  $F = 0.0688$ ), indicating an ongoing inflammatory response.

Lymphocytes (Fig. 6c) decreased from  $28.45 \pm 1.27\%$  before treatment to  $25.68 \pm 1.27\%$  after therapy ( $P < 0.0001$ ;  $F = 0.4798$ ), reflecting shifts in leukocyte populations during infection and recovery.

These findings are largely consistent with previously published studies on canine babesiosis. Similar improvements in red blood cell count, hemoglobin concentration, hematocrit, and platelet levels following combined therapy with antiprotozoal drugs and corticosteroids have been reported by Máthé et al. (2006), Brandão, Hagiwara and Myiashiro (2003), and

Reyers et al. (1998), indicating that early intervention with imidocarb and prednisolone effectively supports hematological recovery. The observed stability in MCHC and RDW aligns with the findings of Onishi et al. (1993) and Birkenheuer (2021), suggesting that regenerative erythropoiesis restores red cell mass without marked alterations in cell size or hemoglobin concentration per erythrocyte. Additionally, the partial restoration of

leukocyte counts and neutrophil predominance after treatment corresponds with the immune modulation patterns described by Solano-Gallego et al. (2016) and Eichenberger et al. (2016). Overall, our results reinforce the evidence that combination therapy not only alleviates hemolytic anemia but also helps normalize inflammatory and immune responses in dogs naturally infected with *B. canis*.



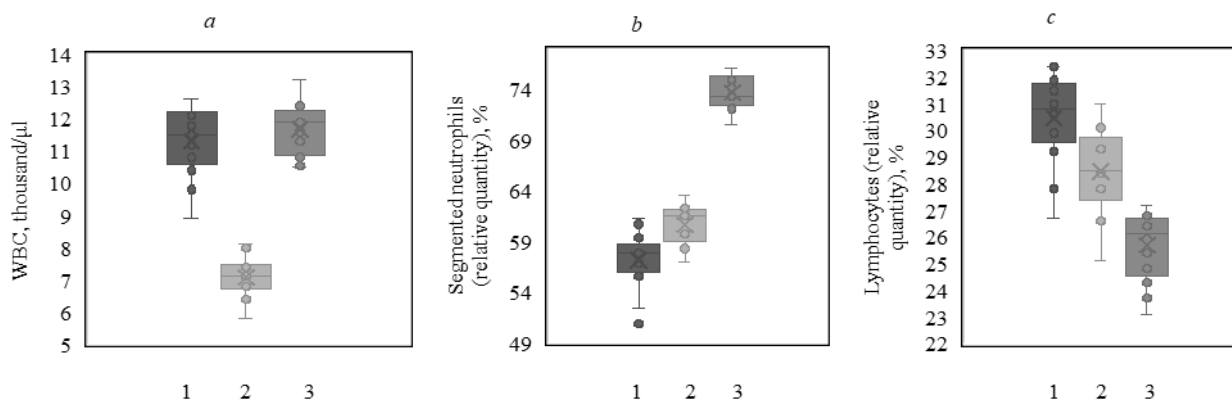

**Figure 6.** (a) Total white blood cell counts (WBC), (b) Relative segmented neutrophils, and (c) Lymphocyte proportions in control dogs and dogs infected with *B. canis* before and after treatment ( $\bar{x} \pm SD$ ,  $n = 13$ ): 1 — clinically healthy control dogs, 2 — infected dogs before therapy, 3 — infected dogs after therapy; <sup>a,b,c</sup> — mean values with unlike letters were significantly different between the groups ( $P < 0.05$ ).

**Conclusions.** Within the first 24 hours of combined therapy with imidopyran (7 mg/kg) and prednisolone (2.2 mg/kg), infected dogs showed early signs of hematological and biochemical recovery. Compared to pre-treatment values, there was a notable increase in platelet and white blood cell counts, as well as the beginning of regenerative changes in erythrocytes. Despite these improvements, some parameters,

including lymphocyte percentages and total protein levels, remained below those of clinically healthy controls, indicating ongoing systemic effects of infection. These findings demonstrate that prompt administration of imidopyran and prednisolone can rapidly mitigate acute manifestations of babesiosis, although continued monitoring is essential to ensure complete recovery.

## References



- Bajer, A., Beck, A., Beck, R., Behnke, J. M., Dwuznik-Szarek, D., Eichenberger, R. M., Farkas, R., Fuehrer, H. P., Heddergott, M., Jokelainen, P., Leschnik, M., Oborina, V., Paulauskas, A., Radzijeuskaja, J., Ranka, R., Schnyder, M., Springer, A., Strube, C., Tolkacz, K. and Walochnik, J. (2022) 'Babesiosis in south-eastern, central and north-eastern Europe: An emerging tick-borne disease of humans and animals', *Microorganisms*, 10, p. 945. doi: 10.3390/microorganisms10050945.
- Baneth, G. (2018) 'Antiprotozoal treatment of Canine babesiosis'. *Veterinary Parasitology*, 254, pp. 58–63. doi: 10.1016/j.vetpar.2018.03.001.
- Birkenheuer, A. J. (2021) 'Babesiosis', in Sykes, J. E. *Greene's Infectious Diseases of the Dog and Cat*, 5<sup>th</sup> ed. Elsevier, pp. 1203–1217. doi: 10.1016/b978-0-323-50934-3.00097-5.
- Birkenheuer, A. J., Buch, J., Beall, M. J., Braff, J. and Chandrashekar, R. (2020) 'Global distribution of canine *Babesia* species identified by a commercial diagnostic laboratory', *Veterinary Parasitology: Regional Studies and Reports*, 22, p. 10047. doi: 10.1016/j.vprsr.2020.100471.
- Boozer, A. L. and Macintire, D. K. (2003) 'Canine babesiosis', *Veterinary Clinics of North America: Small Animal Practice*, 33(4), pp. 885–904. doi: 10.1016/s0195-5616(03)00039-1.
- Brandão, L. P., Hagiwara, M. K. and Myiashiro, S. I. (2003) 'Humoral immunity and reinfection resistance in dogs experimentally inoculated with *Babesia canis* and either treated or untreated with imidocarb dipropionate', *Veterinary Parasitology*, 114(4), pp. 253–265. doi: 10.1016/s0304-4017(03)00130-4.
- CE (The Council of Europe). (1986) *European Convention for the Protection of Vertebrate Animals Used for Experimental and Other Scientific Purposes*. (European Treaty Series, No. 123). Strasbourg: The Council of Europe. Available at: <https://conventions.coe.int/treaty/en/treaties/html/123.htm>.
- CEC (The Council of the European Communities) (2010) 'Directive 2010/63/EU of the European Parliament and of the Council of 22 September 2010 on the protection of animals used for scientific purposes', *The Official Journal of the European Communities*, L 276, pp. 33–79. Available at: <http://data.europa.eu/eli/dir/2010/63/oj>.
- De Koning, H. P. (2017) 'Drug resistance in protozoan parasites', *Emerging Topics in Life Sciences*, 1(6), pp. 627–632. doi: 10.1042/etls20170113.
- Eichenberger, R. M., Riond, B., Willi, B., Hofmann-Lehmann, R. and Deplazes, P. (2016) 'Prognostic markers in acute *Babesia canis* infections', *Journal of Veterinary Internal Medicine*, 30(1), pp. 174–182. doi: 10.1111/jvim.13822.
- Kock, N. and Kelly, P. (1991) 'Massive hepatic necrosis associated with Accidental imidocarb dipropionate toxicosis in a dog', *Journal of Comparative Pathology*, 104(1), pp. 113–116. doi: 10.1016/s0021-9975(08)80093-x.

- Kohn, M., Krücken, J., McKay-Demeler, J., Pachnicke, S., Krieger, K. and von Samson-Himmelstjerna, G. (2019) 'Dermacentor reticulatus in Berlin/Brandenburg (Germany): Activity patterns and associated pathogens', *Ticks and Tick-Borne Diseases*, 10(1), pp. 191–206. doi: 10.1016/j.ttbdis.2018.10.003.
- Máthé, A., Vörös, K., Németh, T., Biksi, L., Hettyey, C., Manczur, F. and Tekes, L. (2006) 'Clinicopathological changes and effect of imidocarb therapy in dogs experimentally infected with *Babesia canis*', *Acta Veterinaria Hungarica*, 54(1), pp. 19–33. doi: 10.1556/avet.54.2006.1.3.
- Máthé, Á., Dobos-Kovács, M. and Vörös, K. (2007) 'Histological and ultrastructural studies of renal lesions in *Babesia canis* infected dogs treated with imidocarb', *Acta Veterinaria Hungarica*, 55(4), pp. 511–523. doi: 10.1556/avet.55.2007.4.10.
- Onishi, T., Suzuki, S., Horie, M., Hashimoto, M., Kajikawa, T., Ohishi, I. and Ejima, H. (1993) 'Serum hemolytic activity of *Babesia gibsoni*-infected dogs: The difference in the activity between self and nonself red blood cells', *The Journal of Veterinary Medical Science*, 55(2), pp. 203–206. doi: 10.1292/jvms.55.203.
- Panti-May, J. A. and Rodríguez-Vivas, R. I. (2020) 'Canine babesiosis: A literature review of prevalence, distribution, and diagnosis in Latin America and the Caribbean', *Veterinary Parasitology: Regional Studies and Reports*, 21, p. 100417. doi: 10.1016/j.vprsr.2020.100417.
- Pawelczyk, O., Kotela, D., Asman, M., Witecka, J., Wilhelmsson, P., Bubel, P. and Solarz, K. (2022) 'The first records of Canine babesiosis in dogs from *Dermacentor reticulatus*-free zone in Poland', *Pathogens*, 11(11), p. 1329. doi: 10.3390/pathogens11111329.
- Penzhorn, B. L., Lewis, B. D., de Waal, D. T. and Lopez Rebollar, L. M. (1995) 'Sterilisation of *Babesia canis* infections by imidocarb alone or in combination with diminazene', *Journal of the South African Veterinary Association*, 66(3), pp. 157–159. Available at: [https://hdl.handle.net/10520/AJA00382809\\_1544](https://hdl.handle.net/10520/AJA00382809_1544).
- Reyers, F., Leisewitz, A. L., Lobetti, R. G., Milner, R. J., Jacobson, L. S. and van Zyl, M. (1998) 'Canine babesiosis in South Africa: More than one disease. Does this serve as a model for falciparum malaria?', *Annals of Tropical Medicine and Parasitology*, 92(4), pp. 503–511. doi: 10.1080/00034983.1998.11813308.
- Rubel, F., Brugger, K., Belova, O. A., Kholodilov, I. S., Didyk, Y. M., Kurzrock, L., Garcia-Perez, A. L. and Kahl, O. (2020) 'Vectors of disease at the northern distribution limit of the genus *Dermacentor* in Eurasia: *D. reticulatus* and *D. silvarum*', *Experimental and Applied Acarology*, 82(1), pp. 95–123. doi: 10.1007/s10493-020-00533-y.
- Scheepers, E., Leisewitz, A. L., Thompson, P. N. and Christopher, M. M. (2011) 'Serial haematology results in transfused and non-transfused dogs naturally infected with *Babesia rossii*', *Journal of the South African Veterinary Association*, 82(3), pp. 136–143. doi: 10.4102/jsava.v82i3.51.
- Schoeman, J. P. and Herrtage, M. E. (2008) 'Adrenal response to the low dose ACTH stimulation test and the cortisol-to-adrenocorticotrophic hormone ratio in Canine babesiosis', *Veterinary Parasitology*, 154(3–4), pp. 205–213. doi: 10.1016/j.vetpar.2008.03.023.
- Sikorski, L. E., Birkenheuer, A. J., Holowaychuk, M. K., McCleary-Wheeler, A. L., Davis, J. M. and Littman, M. P. (2010) 'Babesiosis caused by a large *Babesia* species in 7 immunocompromised dogs', *Journal of Veterinary Internal Medicine*, 24(1), pp. 127–131. doi: 10.1111/j.1939-1676.2009.0440.x.
- Simmonds, R. C. (2017) 'Chapter 4. Bioethics and animal use in programs of research, teaching, and testing', in Weichbrod, R. H., Thompson, G. A. and Norton, J. N. (eds.) *Management of Animal Care and Use Programs in Research, Education, and Testing*. 2<sup>nd</sup> ed. Boca Raton: CRC Press, pp. 35–62. doi: 10.1201/9781315152189-4.
- Solano-Gallego, L., Sainz, A., Roura, X., Estrada-Peña, A. and Miró, G. (2016) 'A review of Canine babesiosis: The European perspective', *Parasites & Vectors*, 9(1), p. 336. doi: 10.1186/s13071-016-1596-0.
- Strobl, A., Künzel, F., Tichy, A. and Leschnik, M. (2020) 'Complications and risk factors regarding the outcomes of Canine babesiosis in Central Europe — A retrospective analysis of 240 cases', *Acta Veterinaria Hungarica*, 68(2), pp. 160–168. doi: 10.1556/004.2020.00031.
- Sumakova, N., Paliy, A., Bogach, M., Kiptenko, A., Bohach, O., Pavlichenko, O., Roman, L. and Bohach, D. (2025) 'Infestation of *Ixodes ricinus* with *Babesia* spp. in natural and anthropogenic habitats of Kharkiv Region and its relationship with the detection of Canine babesiosis', *World's Veterinary Journal*, 15(2), pp. 434–444. doi: <https://doi.org/10.54203/scil.2025.wvj43>.
- Van Emden, H. F. (2019) *Statistics for Terrified Biologists*. 2<sup>nd</sup> ed. Hoboken, NJ: John Wiley & Sons. ISBN 9781119563679.
- Vercammen, F., De Deken, R. and Maes, L. (1996) 'Prophylactic treatment of experimental Canine babesiosis (*Babesia canis*) with doxycycline', *Veterinary Parasitology*, 66(3–4), pp. 251–255. doi: 10.1016/s0304-4017(96)01016-3.
- Vercammen, F., De Deken, R. and Maes, L. (1997) 'Duration of protective immunity in experimental Canine babesiosis after homologous and heterologous challenge', *Veterinary Parasitology*, 68(1–2), pp. 51–55. doi: 10.1016/s0304-4017(96)01063-1.
- VRU (Verkhovna Rada Ukrainy) (2006) 'Law of Ukraine No. 3447-IV of 21.02.2006 'About protection of animals from cruel treatment' [Zakon Ukrainy № 3447-IV vid 21.02.2006 'Pro zakhyst tvaryn vid zhorstokoho povodzhennia'], *News of the Verkhovna Rada of Ukraine [Vidomosti Verkhovnoi Rady Ukrainy]*, 27, art. 230. Available at: <https://zakon.rada.gov.ua/laws/3447-15>. [in Ukrainian].
- Weingart, C., Helm, C. S., Müller, E., Schäfer, I., Skrodzki, M., von Samson-Himmelstjerna, G., Krücken, J. and Kohn, B. (2023) 'Autochthonous *Babesia canis* infections in 49 dogs in Germany', *Journal of Veterinary Internal Medicine*, 37(1), pp. 140–149. doi: 10.1111/jvim.16611.
- Wykes, M. N., Horne-Debets, J. M., Leow, C. Y. and Karunaratne, D. S. (2014) 'Malaria drives T cells to exhaustion', *Frontiers in Microbiology*, 5, p. 249. doi: 10.3389/fmicb.2014.00249.

Received 01.09.2025

Accepted 21.10.2025

Published 17.11.2025

2025 © Nevidnyk-Pravda A. Yu.  0009-0002-8622-7566, Ushakova H. O.  0000-0002-5633-2739

This is an open access article under the terms of the Creative Commons Attribution-NonCommercial-NoDerivs License, which permits use and distribution in any medium, provided the original work is properly cited, the use is non-commercial and no modifications or adaptations are made